

Lungworms and gastrointestinal parasites of domestic cats: a European perspective

Questa è la versione Post print del seguente articolo:

Original

Lungworms and gastrointestinal parasites of domestic cats: a European perspective / Giannelli, Alessio; Capelli, Gioia; Joachimc, Anja; Hinney, Barbara; Losson, Bertrand; Kirkova, Zvezdelina; René Martellet, Magalie; Papadopoulos, Elias; Farkas, Róbert; Napoli, Ettore; Brianti, Emanuele; Tamponi, Claudia; Varcasia, Antonio; Alho, Ana Margarida; Carvalho, Luís Madeira de; Cardoso, Luís; Maia, Carla; Mircean, Viorica; Mihalca, Andrei Daniel; Miró, Guadalupe; Schnyder, Manuela; Cantacessi, Cinzia; Colella, Vito; Cavallera, Maria Alfonsa; Latrofa, Maria Stefania; Annoscia, Giada; Knaus, Martin; Halos, Lénaïg; Beugnet, Frédéric; Otranto, Domenico. - In: INTERNATIONAL JOURNAL FOR PARASITOLOGY. - ISSN 0020-7519. - 47:9(2017), pp. 517-528. [[10.1016/j.ijpara.2017.02.003](https://doi.org/10.1016/j.ijpara.2017.02.003)] - This version is available at: [11388/1175301](https://iris.uniss.it/handle/11388/1175301) since: 2017-05-29T11:28:19Z

Publisher:

Published

DOI:[10.1016/j.ijpara.2017.02.003](https://doi.org/10.1016/j.ijpara.2017.02.003)

Terms of use:

Chiunque può accedere liberamente al full text dei lavori resi disponibili come "Open Access".

Publisher copyright

note finali coverpage

(Article begins on next page)



Contents lists available at ScienceDirect

International Journal for Parasitology

journal homepage: www.elsevier.com/locate/ijpara

Lungworms and gastrointestinal parasites of domestic cats: a European perspective

Alessio Giannelli^a, Gioia Capelli^b, Anja Joachim^c, Barbara Hinney^c, Bertrand Losson^d, Zvezdelina Kirkova^e, Magalie René-Martellet^f, Elias Papadopoulos^g, Róbert Farkas^h, Ettore Napoliⁱ, Emanuele Briantiⁱ, Claudia Tamponi^j, Antonio Varcasia^j, Ana Margarida Alho^k, Luís Madeira de Carvalho^k, Luís Cardoso^l, Carla Maia^m, Viorica Mirceanⁿ, Andrei Daniel Mihalcaⁿ, Guadalupe Miró^o, Manuela Schnyder^p, Cinzia Cantacessi^q, Vito Colella^a, Maria Alfonsa Cavalera^a, Maria Stefania Latrofa^a, Giada Annoscia^a, Martin Knaus^r, Lénaïg Halos^s, Frederic Beugnet^s, Domenico Otranto^{a,*}

^a Dipartimento di Medicina Veterinaria, Università di Bari, 70010 Valenzano, Bari, Italy^b Istituto Zooprofilattico Sperimentale delle Venezie, 35020 Legnaro, Padova, Italy^c Institute of Parasitology, Department of Pathobiology, University of Veterinary Medicine, A-1210 Vienna, Austria^d Faculty of Veterinary Medicine, University of Liège, B-4000 Liège, Belgium^e Department of Parasitology, Trakia University, 6000 Stara Zagora, Bulgaria^f Laboratoire Parasitologie et Maladies Parasitaires, VetAgro Sup campus vétérinaire de Lyon, UR 0346 EPIA, INRA, 69280 Marcy l'Etoile, France^g Laboratory of Parasitology and Parasitic Diseases, Aristotle University, 54124 Thessaloniki, Greece^h Department of Parasitology and Zoology, University of Veterinary Medicine, 1078 Budapest, Hungaryⁱ Dipartimento di Scienze Veterinarie, Università di Messina, 98168 Messina, Italy^j Dipartimento di Medicina Veterinaria, Università di Sassari, 07100 Sassari, Italy^k Interdisciplinary Animal Health Research Centre (CIISA), Faculty of Veterinary Medicine, University of Lisbon, 1300-477 Lisboa, Portugal^l Department of Veterinary Sciences, University of Trás-os-Montes e Alto Douro (UTAD), 5001-801 Vila Real, Portugal^m Global Health and Tropical Medicine, GHM, Instituto de Higiene e Medicina Tropical, IHMT, Universidade Nova de Lisboa, UNL, 1349-008 Lisboa, Portugalⁿ Department of Parasitology, University of Agricultural Sciences and Veterinary Medicine, 400372 Cluj-Napoca, Romania^o Departamento de Sanidad Animal, Facultad de Veterinaria, Universidad Complutense de Madrid, 28040 Madrid, Spain^p Institute of Parasitology University of Zurich, 8006 Zürich, Switzerland^q Department of Veterinary Medicine, University of Cambridge, CB3 0ES Cambridge, United Kingdom^r Merial GmbH, Kathrinenhof Research Center, 83101 Rohrdorf, Germany^s Merial SAS, 29 Avenue Tony Garnier, 69007 Lyon, France

ARTICLE INFO

Article history:

Received 17 December 2016

Received in revised form 23 February 2017

Accepted 24 February 2017

Available online xxxxx

Keywords:

Cats

Lungworms

Gastrointestinal parasites

Epidemiology

Treatment

Diagnosis

Broadline[®]

ABSTRACT

With the exception of *Aelurostrongylus abstrusus*, feline lungworms have been poorly studied. Information on their distribution is patchy and mostly limited to case reports. In this study, the occurrence of feline lungworms and co-infecting gastrointestinal parasites has been investigated in 12 European countries (i.e. Austria, Belgium, Bulgaria, France, Greece, Hungary, Italy, Portugal, Romania, Spain, Switzerland and the United Kingdom). An average of 10 domestic cats, with regular outdoor access, was sampled each month for 12 months, and freshly passed faeces were collected. Stools were processed using a McMaster assay and a quantitative Baermann-Wetzel method. Animals positive for lungworms and/or gastrointestinal parasites were treated with a formulation containing fipronil, (S)-methoprene, eprinomectin, and praziquantel (Broadline[®], Merial), and re-sampled 28 days post-treatment. The association between lungworm infection and risk factors was analysed using statistical medians/means and the efficacy of the treatment against each lungworm species was assessed. Of 1990 cats sampled, 613 (30.8%) were positive for at least one parasite, while 210 (10.6%) were infected by lungworms. The prevalence of lungworm infection varied between the sampled sites, with the highest recorded in Bulgaria (35.8%) and the lowest in Switzerland (0.8%). None of the cats from Austria or the United Kingdom were infected by lungworms. *Aelurostrongylus abstrusus* was the species most frequently detected (78.1%), followed

* Corresponding author.

E-mail address: domenico.otranto@uniba.it (D. Otranto).<http://dx.doi.org/10.1016/j.ijpara.2017.02.003>

0020-7519/© 2017 The Author(s). Published by Elsevier Ltd on behalf of Australian Society for Parasitology.

This is an open access article under the CC BY-NC-ND license (<http://creativecommons.org/licenses/by-nc-nd/4.0/>).Please cite this article in press as: Giannelli, A., et al. Lungworms and gastrointestinal parasites of domestic cats: a European perspective. Int. J. Parasitol. (2017), <http://dx.doi.org/10.1016/j.ijpara.2017.02.003>

by *Troglostrongylus brevior* (19.5%), *Eucoleus aerophilus* (14.8%) and *Oslerus rostratus* (3.8%). The overall efficacy of the treatment was 99% for *A. abstrusus* and 100% for *T. brevior*, *O. rostratus* and *E. aerophilus*. Data presented provide a comprehensive account of the diagnosis, epidemiology and treatment of feline lungworms in Europe, as well as of the occurrence of co-infections by gastrointestinal parasites.

© 2017 The Author(s). Published by Elsevier Ltd on behalf of Australian Society for Parasitology. This is an open access article under the CC BY-NC-ND license (<http://creativecommons.org/licenses/by-nc-nd/4.0/>).

1. Introduction

Nematodes are amongst the most important etiological parasitic agents of gastrointestinal and respiratory alterations in cats (Deplazes et al., 2016; Taylor et al., 2016). It has been estimated that these pathogens affect 20–40% of cats in Europe, with varying prevalence rates, depending upon the pathogen species, the animal population size, the sampling area and the diagnostic procedures (Mircean et al., 2010; Barutzki and Schaper, 2011; Capári et al., 2013; Beugnet et al., 2014; Knaus et al., 2014a; Elsheikha et al., 2016). For instance, studies on lungworms are mostly limited to case reports on clinically affected cats and to a few epidemiological surveys (Traversa et al., 2010). Consequently, the clinical and epidemiological relevance of these nematodes in feline populations has been largely underestimated. In addition, limitations in current diagnostic techniques and inherent difficulties in the morphological identification of species may have hindered progress in this area (Traversa and Di Cesare, 2013; Otranto et al., 2013; Otranto, 2015).

The metastrongyloid *Aelurostrongylus abstrusus* (Strongylida, Angiostrongylidae) (Deplazes et al., 2016) and the trichuroid *Eucoleus aerophilus* (Trichurida, Trichinellidae, syn. *Capillaria aerophila*) (Deplazes et al., 2016) are considered the most important causes of parasite-induced respiratory infection in felids (Anderson, 2000; Traversa and Di Cesare, 2013). Nonetheless, other lungworms may induce verminous bronchopneumonia. These include species of *Troglostrongylus* (Strongylida, Crenosomatidae) (Deplazes et al., 2016), of which increasing reports (Jefferies et al., 2010; Brianti et al., 2012, 2014a) have contributed to raise questions about their actual distribution and clinical relevance in veterinary medicine. Indeed, knowledge of the fundamental biology and epidemiology of this parasite genus is limited, most likely due to the morphological similarity between L1s of *Troglostrongylus brevior* and those of the better-known *A. abstrusus* (Otranto et al., 2013; Traversa and Di Cesare, 2013). In spite of the different anatomical localizations of the adult parasites (with *A. abstrusus* in the bronchioles, alveolar ducts and alveoli, and *T. brevior* in the upper respiratory tract), both species inhabit the lung airways (Gerichter, 1949; Giannelli et al., 2014a), and share the same definitive hosts (i.e. domestic and wild cats, and lynxes) (Gerichter, 1949; Alić et al., 2015; Diakou et al., 2015; Otranto, 2015) and some species of gastropod intermediate hosts (Hobmaier and Hobmaier, 1935; Gerichter, 1949; Giannelli et al., 2014b).

Epidemiological studies of feline lungworms are primarily limited to the Mediterranean area (e.g. Albania, Italy, Spain and Greece) (Jefferies et al., 2010; Knaus et al., 2011; Tamponi et al., 2014; Diakou et al., 2015; Di Cesare et al., 2015a; Giannelli et al., 2015a). Nonetheless, the intricate puzzle regarding their distribution is further complicated by the occurrence of other nematode species, including *Oslerus rostratus* (Strongylida, Filaroididae), *Troglostrongylus subcrenatus* (Strongylida, Crenosomatidae) and *Angiostrongylus chabaudi* (Strongylida, Angiostrongylidae) in both domestic and wild cats (Anderson, 2000; Brianti et al., 2012, 2014b; Varcasia et al., 2014; Deplazes et al., 2016; Giannelli et al., 2016a).

Undoubtedly, information on the distribution of these pathogens of felids needs to be updated and extended to geographical

areas where the occurrence of these parasites has been rarely investigated. Therefore, in the present study, a detailed analysis of the distribution of lungworm species, focusing on metastrongyloids, has been assessed in cats living in 12 European countries, together with data on co-infecting gastrointestinal parasites.

2. Materials and methods

2.1. Study locations

From March 2015 to February 2016, 15 veterinary academic institutions contributed to a multicentric field study: one each in Austria (Vienna), Belgium (Liege), Bulgaria (Stara Zagora), Greece (Thessaloniki), Hungary (Budapest), Romania (Cluj-Napoca), Spain (Madrid), Switzerland (Zurich), and the United Kingdom (Cambridge); three each in Italy (Bari, Messina, Sassari) and in Portugal (northern, central and southern areas, including Lisbon). In addition, in France (Lyon), samples were collected from June 2015 to May 2016. The same procedures were applied across all institutions.

2.2. Inclusion criteria

Approximately 10 cats referred to the Faculty Hospital at each academic institution or to local practitioners were sampled each month. Informed consent and agreement were obtained from the owners of the cats before enrolment. The examination of cats was conducted with regards to animal welfare and the protocol was approved by each local ethics committee. All cats had a history of regular outdoor access (i.e. they were exposed to external environments) and were included in the study only if in good general health condition and if not treated with any anthelmintic drugs at least over the month prior to sample collection. At the first screening, a complete anamnesis, which included animal age, gender, weight class (i.e. less or more than 2.5 kg), geo-referenced locality, lifestyle (i.e. owned, stray or cattery) and occurrence of respiratory alterations were recorded, together with freshly passed faeces (6–10 g), which were collected and processed according to standardized procedures (see Section 2.3).

2.3. Faecal examinations

At each institution, faecal samples were analysed using a standard McMaster technique and a quantitative Baermann-Wetzel method, for the detection of parasites shedding eggs/oocysts and metastrongyloid larvae, respectively.

2.3.1. McMaster assay

Two g of faeces, either fresh or refrigerated at 4 °C, were processed within 24 h. Samples were weighed into a mortar and homogenized with 28 ml of zinc sulphate solution (ZnSO₄, specific gravity = 1.2), until a final volume of 30 ml was reached. The suspension was mixed and filtered through double-layered gauze into a clean beaker cup. McMaster chambers were filled with the faecal suspension using a pipette. After 1–2 min, floating parasitic elements were counted, the number of eggs/oocysts per gram (EPG/OPG) was calculated, and the parasite identified at group

level (Soulsby, 1965; Euzeby, 1981; Zajac, 1994). At the Institute of Parasitology (University of Zurich, Switzerland), the McMaster technique was performed using an oversaturated sodium chloride solution (NaCl, specific gravity = 1.195–1.205).

2.3.2. Baermann-Wetzel method

This assay was performed as described in Giannelli et al. (2015a). Briefly, 1 g of faeces was placed on double-layered gauze, secured with a wire; the sample was settled into a Baermann funnel, filled with 50 ml of tap water, and examined after 24 h. The solution was poured into a tube and centrifuged at 600 g for 5 min; the supernatant was removed and the sediment placed on a microscope slide for examination. Larvae were identified at the genus level, and counted, thus assessing the number of L1s per gram (LPG).

2.4. Treatment and follow-ups

Animals positive for gastrointestinal helminths and/or lungworms were treated by practitioners with a topical application of the combination of fipronil/ (S)-methoprene/eprinomectin/praziquantel (Broadline®, Merial, France). The product, administered according to the manufacturer's instructions, was delivered directly onto the skin in the midline of the neck, between the base of the skull and the shoulder blades in a single spot. Cats weighing 0.8–2.5 kg received one 0.3 ml application, while those of 2.5–7.5 kg body weight received one 0.9 ml application, as indicated in the label dose. Animals were observed for health problems (i.e. skin reactions, drooling or neurological signs) and adverse events were recorded.

Cats scoring positive for lungworm L1s/eggs were followed up 28 days after the treatment. Their faeces were collected and examined as previously described. In the case of further occurrence of lungworm eggs/L1s, an additional treatment was administered and the animal was again examined for the presence of parasites 15 ± 2 days after the second treatment.

2.5. Parasite identification

Following the primary identifications of parasites at each site (see Section 2.3), the sediment of the Baermann-Wetzel test and the supernatant of the flotation solutions, collected from cats positive for lungworms, were transferred to the University of Bari, Italy, where lungworms were morphologically and molecularly identified at species level. Each sample was divided into two aliquots of 1 ml each and preserved in 70% ethanol or 10% formalin, respectively.

2.5.1. Morphological examination and identification of larvae

Larvae and eggs stored in formalin were photographed, measured by an optical microscope (Leica®, DLMB2), analysed with LAS AF 4.1 software, and morphologically identified to species according to key descriptions (Gerichter, 1949; Anderson, 2000; Traversa et al., 2011; Brianti et al., 2012, 2014b; Giannelli et al., 2014b). In the case of metastrongyloids, measurements of larval body length, position of the oral opening and tail morphology (i.e. occurrence of dorsal kinks, depth of incisures and features of terminal endings) were the main features considered and compared with the larval length intervals reported by Gerichter (1949), commonly used for *A. abstrusus*, *T. brevior* and *O. rostratus* differentiation (i.e. 360–390 µm, 300–310 µm and 300–320 µm, respectively).

2.5.2. Molecular confirmation of lungworm larvae

Genomic DNA was extracted from larvae isolated from the Baermann sediment and preserved in 70% ethanol, using a commercial

kit (QIAamp® Fast DNA Stool Mini Kit, Qiagen, GmbH, Hilden, Germany) in accordance with the manufacturer's instructions. A duplex-PCR targeting the ribosomal internal transcribed spacer 2 region (ITS 2) was used for the discrimination of *A. abstrusus* and/or *T. brevior* larvae (Annoscia et al., 2014). Conversely, in samples scoring negative for the previous reaction and/or that contained specimens not identifiable according to their morphology, the 18S rRNA gene was amplified, according to the protocol by Patterson-Kane et al. (2009), and sequenced. Amplicons were resolved in ethidium bromide-stained agarose (Gellyphor, Euro-Clone, Milan, Italy) gels (2%) and sized by comparison with Gene Ruler™ 100-bp DNA Ladder (MBI Fermentas, Vilnius, Lithuania), as a molecular marker. Gels were photographed using Gel Doc 2000 (Bio-Rad, Hercules, CA, USA). Sequences were determined from both strands, using the same primers individually as for the PCR, and the electropherograms were verified manually. The nucleotide sequence was conceptually translated into the amino acid sequence, using the invertebrate mitochondrial code MEGA5 software. Sequences were compared with those available in the GenBank™ database by using the Basic Local Alignment Search Tool (BLAST).

2.6. Statistical analysis

Prevalence values were calculated as the proportion of positive animals to the total number of examined animals, whereas the relative prevalence of each parasite species was calculated as the proportion of cats infected by a given nematode species within the total number of positive results. The association between lungworm prevalence and cat data (i.e. location, gender, age, lifestyle and co-infection with other parasites) was investigated using a χ^2 test. The animals were categorized into four age classes (i.e. <6, 6–12, 12–24 and >24 months). The seasonality of lungworm diagnosis was evaluated according to the climatic region (Mediterranean area: Italy, Spain, Portugal and Greece; continental area: Bulgaria, France, Switzerland, Belgium, Hungary and Romania).

2.7. Evaluation of the treatment efficacy

The geometric means for each species of lungworm LPG/EPG were calculated after transformation of the data (count +1) into the natural logarithm. The efficacy of the treatment was assessed as a percentage, using the formula: efficacy (%) = 100[(C – T)/C], where C was the geometric mean of larvae before the treatment and T was the geometric mean following the first administration of the product. The efficacy of the treatment was estimated by an ANOVA, followed by a Tukey test for pairwise comparisons. All analyses were two-sided and the significance level was set at $P < 0.05$. The software used was SPSS for Windows, version 13.0.

2.8. Data accessibility

Raw data on animal location, age, co-infections, and positivity for lungworms are available on Mendeley data (Doi: <http://dx.doi.org/10.17632/y6krk94vdp.1>).

3. Results

3.1. Sampled population

A total of 1990 domestic cats (i.e. 935 males, 1043 females, 12 gender not reported), recruited from 424 different localities, were sampled (Table 1). Animals were aged from 30 days to 24 years (mean 3.2 years, median 2.2 months). Of these, 322 (16.2%) were less than 6 months old, 462 (23.2%) between 6 months and 1 year old, 372 (18.7%) between 1 and 2 years old, and 815 (41.0%) were

Table 1
Overall number and local prevalence (%) of gastrointestinal and respiratory parasites (groups) detected during the examination of faecal samples from cats in each sampling area. Data are shown according to the frequency of infection by each parasite.

	Austria		Belgium		Bulgaria		France		Greece		Hungary		Italy			Portugal			Romania		Spain		Switzerland		United Kingdom		Total		
	Vienna (n = 80)	Liege (n = 108)	Stara Zagora (n = 120)	Lyon (n = 92)	Thessaloniki (n = 118)	Budapest (n = 120)	Bari (n = 120)	Sassari (n = 138)	Messina (n = 170)	Centre and South (n = 120)	Lisbon (n = 120)	North (n = 120)	Cluj-Napoca (n = 120)	Madrid (n = 200)	Zurich (n = 124)	Kingdom Cambridge (n = 120)	Cluj-Napoca (n = 120)	Madrid (n = 200)	Zurich (n = 124)	Kingdom Cambridge (n = 120)	Cluj-Napoca (n = 120)	Madrid (n = 200)	Zurich (n = 124)	Kingdom Cambridge (n = 120)	Cluj-Napoca (n = 120)	Madrid (n = 200)		Zurich (n = 124)	Kingdom Cambridge (n = 120)
Ascarids	2 (2.5)	22 (20.4)	37 (30.8)	20 (21.7)	48 (40.7)	22 (18.3)	7 (5.8)	27 (19.6)	10 (5.9)	25 (20.8)	19 (15.8)	25 (20.8)	30 (25.0)	19 (9.5)	13 (10.5)	3 (3.6)	30 (25.0)	19 (9.5)	13 (10.5)	3 (3.6)	30 (25.0)	19 (9.5)	13 (10.5)	3 (3.6)	30 (25.0)	19 (9.5)	13 (10.5)	3 (3.6)	329 (16.5%)
Lungworms	-	2 (1.9)	43 (35.8)	7 (7.6)	13 (11.0)	30 (25.0)	20 (16.7)	16 (11.6)	26 (15.3)	2 (1.7)	14 (11.7)	3 (2.5)	20 (16.7)	13 (6.5)	1 (0.8)	1 (0.8)	20 (16.7)	13 (6.5)	1 (0.8)	1 (0.8)	20 (16.7)	13 (6.5)	1 (0.8)	1 (0.8)	20 (16.7)	13 (6.5)	1 (0.8)	210 (10.6%)	
Coccidia	3 (3.8)	4 (3.7)	12 (10.0)	3 (3.3)	9 (7.6)	-	1 (0.8)	23 (16.7)	6 (3.5)	5 (4.2)	19 (15.8)	7 (5.8)	5 (4.2)	20 (10.0)	8 (3.2)	4 (4.8)	5 (4.2)	20 (10.0)	8 (3.2)	4 (4.8)	5 (4.2)	20 (10.0)	8 (3.2)	4 (4.8)	5 (4.2)	20 (10.0)	8 (3.2)	129 (6.5%)	
Hookworms	-	-	34 (28.3)	-	5 (4.2)	-	2 (1.7)	2 (1.5)	5 (2.9)	15 (12.5)	7 (5.8)	-	15 (12.5)	4 (2)	-	-	15 (12.5)	4 (2)	-	-	15 (12.5)	4 (2)	-	-	15 (12.5)	4 (2)	-	89 (4.5%)	
Taenia spp.	2 (2.5)	-	1 (0.8)	6 (6.5)	-	-	-	4 (2.9)	1 (0.6)	-	1 (0.8)	-	-	1 (0.5)	4 (5.0)	-	2 (1.7)	1 (0.5)	4 (5.0)	-	2 (1.7)	1 (0.5)	4 (5.0)	-	2 (1.7)	1 (0.5)	22 (1.1%)		
Strongyloides sp.	-	-	16 (13.3)	-	-	-	-	-	-	-	-	-	-	-	-	-	-	-	-	-	-	-	-	-	-	-	-	16 (0.8%)	
Giardia	2 (2.5)	-	-	-	3 (2.5)	-	-	-	-	-	-	-	-	8 (4.0)	-	-	-	-	-	-	-	8 (4.0)	-	-	-	-	-	14 (0.7%)	
Joyeuxiella pasqualei	-	-	-	-	12 (10.2)	-	-	-	-	-	-	-	-	-	-	-	-	-	-	-	-	-	-	-	-	-	-	12 (0.6%)	
Dipylidium caninum	-	-	3 (2.5)	-	-	-	2 (1.7)	-	-	-	-	-	-	1 (0.5)	-	-	-	-	-	-	-	1 (0.5)	-	-	-	-	-	6 (0.3%)	
Trichuris spp.	-	-	-	-	-	-	-	-	-	-	-	-	-	-	-	-	-	-	-	-	-	-	-	-	-	-	-	3 (0.2%)	
Hymenolepis diminuta	-	-	-	-	-	-	-	-	-	-	-	-	-	-	-	-	-	-	-	-	-	-	-	-	-	-	-	2 (0.1%)	

over 2 years old. Data on the age of the remaining 19 cats was unavailable. Most of the animals (1448, 72.8%) were owned (i.e. they lived indoors but had daily outdoor access), whereas 301 (15.1%) and 238 (12.0%) cats were previously strays or housed in catteries, respectively. No data was available for the remaining three animals.

A total of 613 cats (30.8%, 95% Confidence Interval (CI): 29–33%) were infected by at least one parasitic pathogen; ascarids were the most prevalent parasites (16.5%, 95% CI: 15–18%), followed by lungworms (10.6%, 95% CI: 9–12%), coccidia (6.5%, 95% CI: 5–8%) and hookworms (4.5%, 95% CI: 4–5%) (Table 1).

3.2. Distribution of cats infected by lungworms

Lungworms were recorded in 88/424 (20.8%) localities from all the countries examined, with the exception of Austria and the United Kingdom (Fig. 1). The prevalence of the infections varied among the sampled sites, with the highest recorded in Bulgaria (35.8%) and the lowest in Switzerland (0.8%) ($\chi^2 = 188.64$; $P < 0.001$). Amongst the lungworm-infected animals, 110 (52.4%) were co-infected by gastrointestinal parasites, with two ($n = 72$; 65.5%), three ($n = 28$; 25.5%) or four ($n = 10$; 9.1%) parasite species detected simultaneously (Table 2). Animals positive for lungworms ($n = 210$; 10.6%) were aged from 1 month to 15 years (arithmetic mean 2.1 years, median 1.5 years), with different prevalences according to the risk factors assessed (Table 3). A significantly higher prevalence was found in cats younger than 2 years ($\chi^2 = 14.562$; $P = 0.002$) or in those co-infected by other gastrointestinal parasites ($\chi^2 = 17.024$; $P < 0.001$) (Table 3).

3.3. Lungworm species

Four lungworm species were detected by morphological and/or molecular analyses. In particular, 178 cats (84.8%) were positive for a single lungworm species, and 32 (15.2%) were infected by more than one species (Table 4). *Aelurostrongylus abstrusus* was the species most frequently diagnosed ($n = 164$; 78.1%; 95% CI: 72–83%), followed by *T. brevior* ($n = 41$; 19.5%, 95% CI: 15–25%), *E. aerophilus* ($n = 31$; 14.8%; 95% CI: 11–20%) and *O. rostratus* ($n = 8$; 3.8%; 95% CI: 2–7%) (Table 4). The identification of 172 samples was assessed by studying the morphology of L1s (see Section 3.6), and was confirmed by the duplex-PCR. Conversely, 30 samples (i.e. 10 from Greece, six from Italy, four from Romania, four from Spain, three from Portugal, two from Hungary, one from France) contained unidentifiable L1s. Their identification was assessed by amplifying the 18S rRNA gene and sequences showed 100% nucleotide identity with those of the same species deposited in GenBank™ (*A. abstrusus*, AJ920366 and *T. brevior*, JX290562). No sequences were obtained for the eight samples positive for *O. rostratus*.

3.4. Evaluation of larval/egg shedding, cat age and diagnosis seasonality

The prevalence of lungworm infections and their distribution are reported in Table 4 according to the sampled areas. The infection intensity (expressed as the number of LPG/EPG) varied among the lungworm species, with a mean of 8094.9 *A. abstrusus* LPG, 742.5 *T. brevior* LPG, 237.5 *O. rostratus* LPG and 143 *E. aerophilus* EPG. Cats from Portugal, Italy (Bari), Hungary and Bulgaria shed the highest numbers of *A. abstrusus* (mean LPG = 90,492.9, range 50–620,000), *T. brevior* (mean LPG = 1601, range 60–4000), *O. rostratus* (mean LPG = 441 LPG, range 102–986), and *E. aerophilus* EPG (mean EPG = 169.2, range 100–400), respectively. Infections by *A. abstrusus* and *E. aerophilus* were most frequently diagnosed in animals aged from 6 months to 2 years, whereas those by *T. brevior* in cats younger than 1 year of age (Fig. 2); however, these cor-



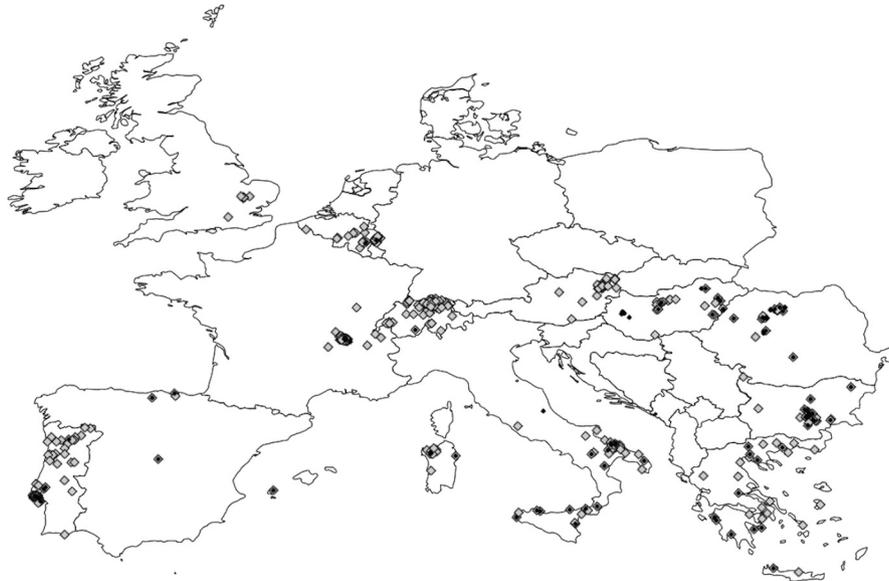

Fig. 1. The geographical distribution of cats in this study which were infected by lungworms. Grey-shaded squares represent locations where cats were free of infection, and black squares represent locations where infected individuals were detected. Where cats were collected from the same location, some markers overlie each other.

Table 2

Occurrence and frequency (%) of infections by lungworms and co-infections with other parasite groups according to the animal age classes, assessed for 210 lungworm-infected cats.

	Age intervals (months)				Total (N = 210)
	< 6 (n = 39, 18.6)	6–12 (n = 62, 29.5)	12–24 (n = 37, 17.6)	>24 (n = 72, 34.3)	
Lungworms (LW)	18 (8.6)	24 (11.4)	19 (9.1)	39 (18.6)	100 (47.6)
LW mixed infections					
Ascarids (A)	13 (6.2)	13 (6.2)	4 (1.9)	9 (4.3)	39 (18.6)
Hookworms (HW)	–	10 (4.8)	3 (1.4)	7 (3.3)	20 (9.5)
Coccidia (C)	4 (1.9)	1 (0.5)	1 (0.5)	1 (0.5)	7 (3.3)
Taenia spp.	–	2 (4.2)	–	1 (0.5)	3 (1.4)
Dipylidium caninum	–	2 (4.2)	–	–	2 (1.0)
Strongyloides sp.	–	1 (0.5)	–	–	1 (0.5)
A + HW	–	5 (2.4)	5 (2.4)	3 (1.4)	13 (6.2)
HW + Strongyloides sp.	–	–	1 (0.5)	4 (1.9)	5 (2.4)
A + C	–	2 (1.0)	1 (0.5)	–	3 (1.4)
A + Taenia spp.	–	1 (0.5)	–	1 (0.5)	2 (1.0)
HW + C	–	–	–	1 (0.5)	1 (0.5)
HW + Taenia spp.	–	–	1 (0.5)	–	1 (0.5)
A + Strongyloides sp.	–	1 (0.5)	–	–	1 (0.5)
A + Hymenolepis diminuta	–	–	–	1 (0.5)	1 (0.5)
A + Joyeuxiella pasqualei	–	–	–	1 (0.5)	1 (0.5)
HW + A + Taenia spp.	2 (1.0)	–	2 (1.0)	–	4 (1.9)
HW + A + Strongyloides sp.	1 (0.5)	–	–	1 (0.5)	2 (1.0)
HW + C + Strongyloides sp.	1 (0.5)	–	–	1 (0.5)	2 (1.0)
HW + A + Trichuris spp.	–	–	–	1 (0.5)	1 (0.5)
HW + C + A	–	–	–	1 (0.5)	1 (0.5)

relations were not statistically significant. Six out of the eight *O. rostratus*-positive cats were older than 2 years. Lungworm infections were diagnosed throughout the study period, with the majority of cases reported in the spring (74/499, 14.8%) and winter of 2015 (51/422; 12.1%) ($\chi^2 = 18.132$; $P < 0.01$). The largest number of cats infected by metastrongyloids was recorded during spring (41%) or winter (36.6%), in Mediterranean or continental areas, respectively.

3.5. Clinical observations

Respiratory alterations (i.e. cough, dyspnoea, and nasal discharge) were reported in 14 (6.7%) cats positive for lungworms. The age of clinically affected animals was 7 months (mean 11.6 months, range 3 months to 3 years). Five of these cats were infected by *A. abstrusus* or by *T. brevior*, respectively, one was co-

infected with both species and three were infected by *A. abstrusus* and *E. aerophilus*, with mean numbers of 772.4 (range 19–187,200 LPG) and 1345.4 (range 63–4000 LPG) for *A. abstrusus* and *T. brevior* LPG, respectively, and 50 *E. aerophilus* EPG. Three cats (mean age 5.5 months) infected by *A. abstrusus* from Lisbon (Portugal) and one co-infected by *E. aerophilus* from Cluj Napoca (Romania) died over the course of the study; these shed the largest number of *A. abstrusus* LPG recorded (mean LPG = 358,925; range = 137,500–620,000).

3.6. Morphological identification of larvae

From 180 samples which were morphologically and molecularly identified, more than 3000 metastrongyloid larvae stored in

Table 3
Risk factors for infection by lungworms in cats.

Parameter	Class	Number tested	Positive (%)	Chi-square	Significance
Age (months)	<6	322	35 (10.9)	14.562	P = 0.002
	6–12	462	64 (13.9)		
	12–24	372	47 (12.6)		
	>24	815	62 (7.6)		
Climatic area	Continental	763	73 (9.6)	1.273	ns ^a
	Mediterranean	1227	137 (11.2)		
Gender	Female	1043	114 (10.9)	0.309	ns ^a
	Male	935	95 (10.2)		
Other infections	No	1525	137 (9.0)	17.024	P < 0.001
	Yes	465	73 (15.7)		
Lifestyle	Owned	1448	159 (11.0)	2.584	ns
	Stray	301	33 (11.0)		
	Cattery	238	18 (7.6)		

ns, not significant.

^a Data was not available for 19 cats.**Table 4**
Prevalence (%) of lungworm species and their distributions according to the sampled areas (see notes for information on the co-infections).

Sampling areas (animals positive for lungworms, %)	Lungworm species			
	<i>Aelurostrongylus abstrusus</i>	<i>Troglostrongylus brevior</i>	<i>Eucoleus aerophilus</i>	<i>Oslerus rostratus</i>
Belgium (n = 2/108, 1.9%)	1		1	
Bulgaria (n = 43/120, 35.8%)	20 + 7 ^a + 4 ^b + 2 ^d	6 + 4 ^b + 1 ^c + 2 ^d	3 + 7 ^a + 1 ^c + 2 ^d	
France (n = 7/92, 7.6%)	4		1	2
Greece (n = 13/118, 11%)	8 + 2 ^a		3 + 2 ^a	
Hungary (n = 30/120, 25%)	27			3
Italy, Bari (n = 20/120, 16.7%)	2 + 4 ^b	13 + 4 ^b		1
Italy, Sassari (n = 16/138, 11.6%)	14 + 2 ^b	2 ^b		
Italy, Messina (n = 26/170, 15.3%)	22	3	1	
Portugal, Centre and South (n = 2/120, 1.7%)	2			
Portugal, Lisbon (n = 14/120, 11.7%)	14			
Portugal, North (n = 3/120, 2.5%)	1		2	
Romania (n = 20/120, 16.7%)	12 + 5 ^a		3 + 5 ^a	
Spain (n = 13/200, 6.5%)	5 + 5 ^b	1 + 5 ^b		2
Switzerland (n = 1/124, 0.8%)	1			
Total	164	41	31	8
(N = 210/1990, 10.6%)	(133 + 14 ^a + 15 ^b + 2 ^d)	(23 + 15 ^b + 1 ^c + 2 ^d)	(14 + 14 ^a + 1 ^c + 2 ^d)	8

^a *Aelurostrongylus abstrusus* and *E. aerophilus*.^b *Aelurostrongylus abstrusus* and *T. brevior*.^c *Troglostrongylus brevior* and *E. aerophilus*.^d *Aelurostrongylus abstrusus*, *T. brevior* and *E. aerophilus*.

formalin were measured and, of those, 1250 were processed for detailed morphological identification.

3.6.1. Body length of larvae

Those specimens included 967 *A. abstrusus*, 264 *T. brevior*, and 19 *O. rostratus* L1s, and their mean length was 364.1 ± 35.5 μm (range 210.4–495.1 μm), 304.1 ± 27.9 μm (range 203.2–382.2 μm) and 332.1 ± 35.9 μm (range 216.6–366.8 μm), respectively. The body length of *A. abstrusus* L1s displayed some difference according to sampling countries (ANOVA, F = 25.233, P < 0.001) (Table 5). When compared with the larval length reference intervals used for *A. abstrusus*, *T. brevior* and *O. rostratus* discrimination, only 346 (35.7%), 47 (17.8%) and 10 (52.6%) L1s were, respectively, within the expected range (Fig. 3). In particular, 407 (42.1%) *A. abstrusus* L1s measured less than 360 μm, whereas 111 (42.0%) *T. brevior* and 18 (94.7%) *O. rostratus* L1s exceeded the expected upper length limit (Fig. 3). Overall, 536 metastrongyloid L1s (42.9%) were included in the range 310–360 μm.

3.6.2. Morphological features of larvae

The morphology of the anterior extremity and the position of the oral opening of L1s were consistent with the species of metastrongyloids examined, whereas slight variations in the shape of the

caudal extremity were detected within the same species. In particular, the tail shape was variable and differences in the morphology of dorsal kinks, incisure depths and terminal endings were recorded. In brief, L1s of *A. abstrusus* featured a slender anterior extremity, with a short and terminal oral opening leading into a narrow vestibule; the tail was bent into an S-shape, with a visible dorsal kink, distinct deep dorsal and ventral incisures, and a terminal knob-like extremity (Fig. 4A). Larvae of *T. brevior* were characterised by a clear and pointed anterior extremity, with a sub-terminal oral opening; the tail featured a deep dorsal incision, which divided the extremity into two appendices (a shallow ventral one and a slender dorsal one). The S-shape of the posterior extremity was not obvious, and the ending was straight and gradually tapered (Fig. 4B). Finally, *O. rostratus* L1s were characterized by a rounded head, with a central oral opening and a cylindrical buccal capsule; the tail was slightly undulated, with a deep ventral notch and a shallow dorsal one. The notch ended in a minute spine (Fig. 4C).

3.7. Evaluation of treatment efficacy

The treatment efficacy against lungworms was assessed in 198 cats. Twelve cats did not complete the assessment. At enrolment,

cats shed a mean of 508.7 LPG, 742.5 LPG, and 237.5 LPG of *A. abstrusus*, *T. brevior*, and *O. rostratus*, respectively, and a mean of 153.3 EPG of *E. aerophilus*. All cats tested negative for lungworm larvae after a single treatment, with the exception of three animals from Sassari (Italy), one from Sicily (Italy), and one from France, which were positive for *A. abstrusus*. The overall efficacy of Broadline® was 99% for *A. abstrusus* and 100% for *T. brevior*, *O. rostratus* and *E. aerophilus*, respectively ($P < 0.05$). Clinical respiratory signs subsided in all treated animals. No adverse reactions related to the treatment were observed. The treatment efficacy in animals co-infected by ascarids (21 cats), hookworms, *Strongyloides* sp. (11 cats), *Taenia* spp. (eight cats), *Dipylidium caninum* (two cats), *Hymenolepis diminuta* and *Joyeuxiella pasqualei* (one cat) was 100% ($P < 0.05$).

4. Discussion

Data from the present study provides a comprehensive picture of the diagnosis, epidemiology and treatment of feline lungworms in Europe, as well as of the occurrence of co-infections by other gastrointestinal parasites. Indeed, whilst indicating that the prevalence and composition of the endoparasitic fauna of domestic cats is extremely diversified, results also point out that ascarids are the most prevalent parasitic nematodes, as shown in previous reports (Beugnet et al., 2014; Knaus et al., 2014a; Giannelli et al., 2015a; Takeuchi-Storm et al., 2015). The cosmopolitan distribution of ascarids (mainly *Toxocara cati*) is most likely linked to their biology and ecology (e.g. the extreme resistance of eggs to adverse climatic conditions, lactogenic transmission), which drastically increases

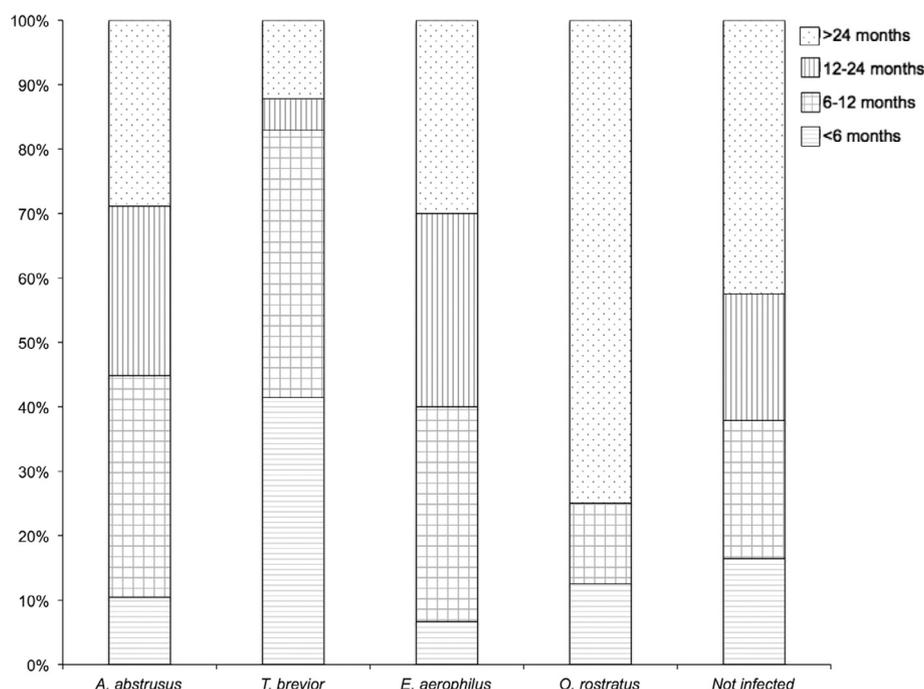

Fig. 2. Distribution (as a percentage) of cats uninfected and infected by lungworms (*Aelurostrongylus abstrusus*, *Troglstrongylus brevior*, *Eucoleus aerophilus*, *Oslerus rostratus*) according to their age classes.

Table 5

Analysis of lungworm L1 length (μm) according to species and sampling area.

Lungworm species	Sampling area	Specimens measured (n)	Mean length \pm S.D.	95% CI for the mean		MIN-MAX length
				Lower	Upper	
<i>Aelurostrongylus abstrusus</i>	Italy, Bari	16	364.7 ^a \pm 32.71	347.28	382.14	305.2–406.1
	Portugal, Lisbon	109	360.2 ^b \pm 42.35	352.17	368.25	210.4–448.4
	Romania	31	397.3 ^{a,b,c,d,e,f} \pm 15.68	391.58	403.09	368.8–433.2
	Bulgaria	377	350.8 ^c \pm 32.72	347.53	354.16	234.9–417.6
	Italy, Sassari	166	386.5 \pm 30.04	381.93	391.14	301.1–495.1
	Italy, Messina	144	365.5 ^d \pm 27.06	361.08	369.99	261.9–424.0
	Hungary	51	381.8 \pm 37.22	371.37	392.31	296.8–456.7
	Spain	66	353.4 \pm 28.28	346.49	360.40	287.5–409.8
	France	7	375.3 ^f \pm 24.86	352.35	398.34	326.5–395.0
	Total	967	363.9 \pm 35.37	361.69	366.15	210.4–495.1
	<i>Troglstrongylus brevior</i>	Italy, Bari	103	309.8 ^g \pm 35.07	303.01	316.71
Italy, Sassari		6	315.2 \pm 25.98	287.96	342.50	280.8–356.7
Italy, Messina		21	311.2 \pm 12.71	305.49	317.07	276.9–340.5
Bulgaria		117	296.4 ^g \pm 20.86	292.58	300.22	242.9–352.7
Spain		17	308.9 \pm 23.99	296.58	321.25	256.7–369.3
Total		264	304.0 \pm 27.87	300.69	307.45	203.2–382.2
<i>Oslerus rostratus</i>	Italy, Bari	7	298.7 ^h \pm 38.82	262.79	334.60	216.6–331.0
	Spain	12	353.2 ^h \pm 9.93	346.87	359.48	336.3–366.8
	Total	19	333.1 \pm 35.94	315.78	350.43	216.6–366.8

Each letter (a–h) corresponds to the same significant difference. CI, confidence interval.



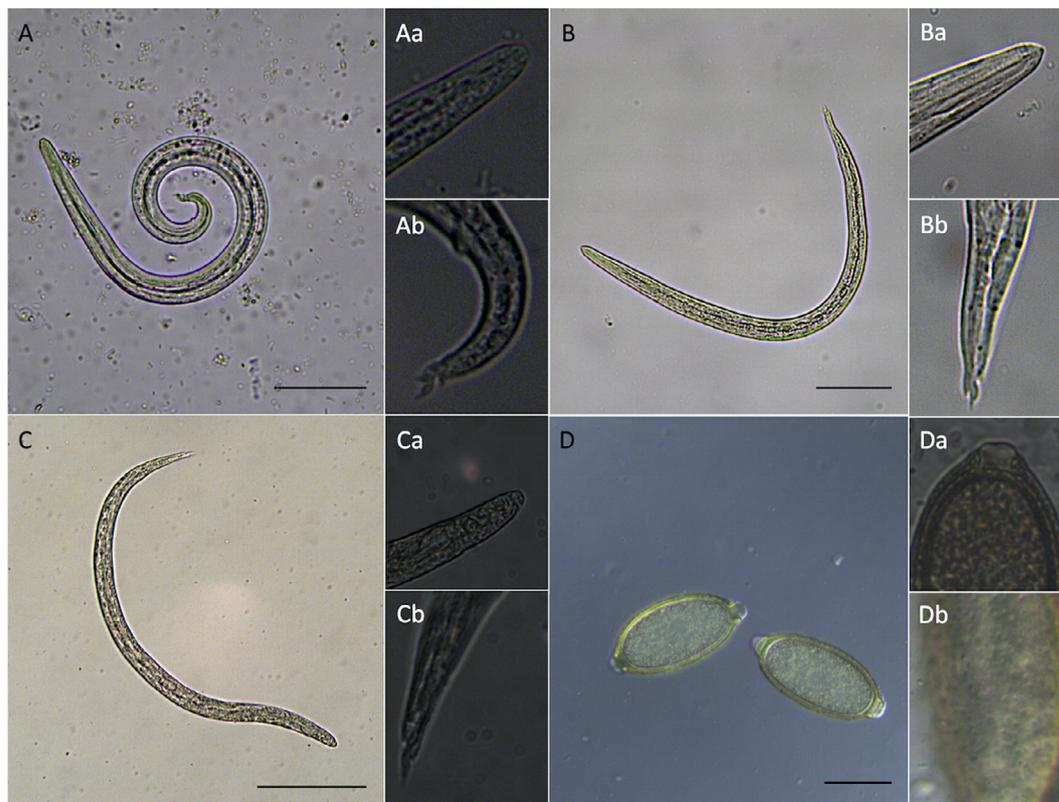

Fig. 3. Feline lungworm infections diagnosed during this study (scale bars = 100 μm). L1s of *Aelurostrongylus abstrusus* (A), *Troglstrongylus brevior* (B), and *Oslerus rostratus* (C), with magnifications of the anterior (Aa, Ba, Ca) and posterior extremities (Ab, Bb, Cb). Eggs of *Eucoleus aerophilus* (D), with particulars of the polar plug (Da) and of the net-like surface of the egg (Db).

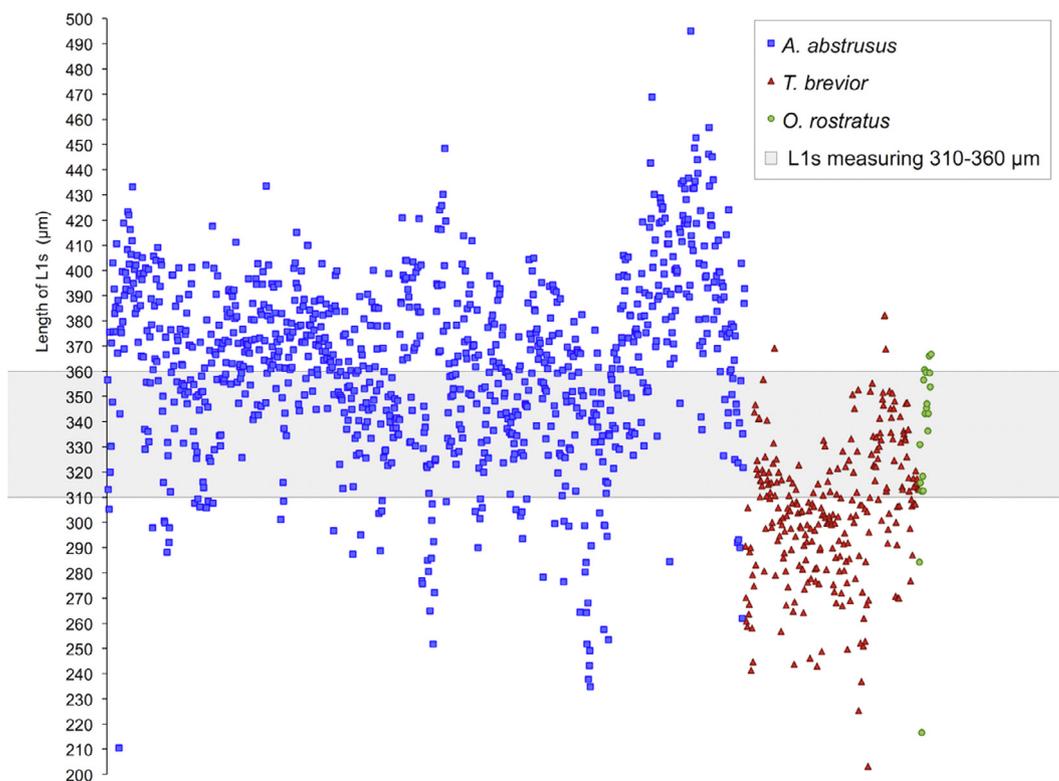

Fig. 4. Range of length (μm) of metastrongyloid L1s according to the species examined. The majority of *Aelurostrongylus abstrusus* (squares), *Troglstrongylus brevior* (triangles), and *Oslerus rostratus* (circles) specimens were within the range 310–360 μm (grey shaded region).

the circulation of this nematode amongst susceptible hosts. Surprisingly, lungworms were the second most frequent group of nematodes diagnosed in the study population, and in half of the cases they concurred with other gastrointestinal parasites including tapeworms, hookworms and coccidia, demonstrating a high level of parasitic co-infection in cats. The simultaneous detection of lungworms together with ascarids, *Joyeuxiella pasqualei* or *Taenia* spp. (Table 1) suggests that infected cats preyed on rodents, which may act as reservoirs for all these pathogens and therefore as a source of infection (Gerichter, 1949; Anderson, 2000; Reperant et al., 2009; Waap et al., 2014; Schuster et al., 2016). Indeed, paratenic hosts play a relevant, but poorly studied, epidemiological role in the distribution of these parasites. Similarly, the finding of *Hymenolepis diminuta* in cats could be associated with the consumption of infected rodents harbouring mature proglottids (Owen, 2005; Schuster et al., 2016).

Based on the results reported herein, at least one out of 10 cats in this study is at risk of lungworm infection in European countries, thus suggesting that these pathogens are more widespread than previously thought (Payo-Puente et al., 2008; Traversa et al., 2010; Beugnet et al., 2014). As previously indicated for *Angiostrongylus vasorum* of canids (Morgan et al., 2009), the geographical distribution of feline lungworms is patchy but stable in endemic spots, as the infection has been consistently detected in the same sampling sites, even years after its first description. Although literature reports are often not comparable due to inconsistent sampling procedures, the number of positive cats recorded in Lisbon (i.e. 11.7%) is similar to that recorded in the same locality from June 2009 to December 2011 (i.e. 12–12.4%) (Nabais et al., 2014; Waap et al., 2014). Conversely, when prevalence data is assessed on a wider scale (e.g. at the regional or national level), comparisons are probably baseless. This explains, for instance, the difference in infection rates detected among the three Italian regions screened (i.e. Apulia, Sardinia and Sicily) both in the present study and previously (Tamponi et al., 2014; Giannelli et al., 2015a), or those assessed in Greece, Hungary, Romania and Spain in previous surveys (Miró et al., 2004; Capári et al., 2013; Mircean et al., 2010; Diakou et al., 2015). Based on these results, feline lungworms cannot be considered as emerging pathogens, as limited data is available to draw conclusions on their changing distribution. The prevalence of the infection and number of LPG/EPG detected vary amongst the cat populations sampled and the lungworm species. Whether this is associated with climatic and ecological factors affecting parasite development and/or of their intermediate/paratenic hosts, or to regular anthelmintic treatment of cats, is yet to be determined. However, a recent survey on parasites of domestic cats has demonstrated that the administration of regular anthelmintic treatments drastically reduces the risk of *T. cati* infection (Beugnet et al., 2014). Based on this knowledge, we speculate that owned cats living in Bulgaria, Hungary, Italy, Romania or Portugal were treated less frequently than those from other countries, where only a few individuals were positive for lungworms (e.g. Switzerland and Belgium) (Matos et al., 2015). In the meantime, the lack of detection of lungworm-positive cats in Austria and in the United Kingdom suggests that the prevalence of feline metastrongyloids in those areas is low, as indicated by a single report of *A. abstrusus* in a kitten from Liverpool (Philbey et al., 2014). To the best of the authors' knowledge, this is the first study assessing the occurrence of feline lungworms in Belgium, France and Switzerland, from where only isolated case reports were previously available (Traversa et al., 2010).

The design of the study did not allow us to determine when the cats had become infected by the parasites; however, the infection was more frequently detected during winter and spring. Although this data prevents us from drawing definitive conclusions, a similar finding was recorded for *A. abstrusus* in Germany (Taubert et al.,

2009; Barutzki and Schaper, 2011). Due to the limited knowledge of the epidemiology of the infection in the intermediate and paratenic hosts, the existence of seasonality in feline lungworm infection is difficult to assess. In contrast, whilst analysing the seasonal trend of *A. vasorum* diagnosis in dogs from England, Wales and Scotland during the period 2005–2008, Morgan and colleagues (2010) concluded that the peak of canine angiostrongylosis cases in winter and spring was related to an increase in infected gastropod numbers over the previous months. One might hypothesize that the dynamic of metastrongyloid infections in cats ensues from periodic variations associated with the biology of the gastropod intermediate hosts (López et al., 2005; Jeżewski et al., 2013; Di Cesare et al., 2013; Giannelli et al., 2014b); however, the interactions between snails and paratenic hosts should also be the subject of further investigations. Indeed, a number of other factors, such as the contamination of the environment with infective L3s released via the gastropod mucus and the “intermediasis” (Giannelli et al., 2015b; Colella et al., 2015) should be taken into account when considering the possibility that a definitive host comes into contact with the parasite.

The detection of up to four respiratory nematode species in cats indicates that polyspecific infections are likely to occur in felids. This is not surprising, considering the number of bronchopulmonary nematodes of sheep and goats (i.e. *Cystocaulus ocreatus*, *Muellerius capillaris*, *Protostrongylus rufescens* and *Dictyocaulus filaria*) (Anderson, 2000; Alasaad et al., 2009), or the cardiopulmonary nematodes of canids, which include a main species (i.e. *A. vasorum*) plus others, characterised by a more limited geographical distribution (i.e. *Crenosoma vulpis*, *Oslerus osleri*, *Filaroides hirthei*, *Eucoleus boehmi*, and *E. aerophilus*) (McGarry and Morgan, 2009; Traversa et al., 2010; Latrofa et al., 2015; Colella et al., 2016; Tolnai et al., 2015; Hođžić et al., 2016).

A similar scenario occurs in felids, with *A. abstrusus* representing the species more frequently diagnosed, probably due to its wide host range (Giannelli et al., 2016a) and its cosmopolitan distribution; this, outside Europe, includes Africa (Di Cesare et al., 2016), the Americas (Fiorello et al., 2006; Gerdin et al., 2011), Australia (Foster et al., 2004), the Middle East (Abu-Madi et al., 2007) China (Yang and Liang, 2015) and the Russian Far East (González et al., 2007). The diagnosis of this lungworm species in each category of cats analysed in this study indicates that feline aelurostrongylosis threatens almost all cats with access to outdoor environments, irrespective of their age, gender or geographical location. This is in agreement with previous studies (Beugnet et al., 2014; Giannelli et al., 2015a), but in contrast to others, in which adult (Mircean et al., 2010; Capári et al., 2013; Knaus et al., 2014a) or young (Traversa et al., 2008) animals more frequently scored positive. Theoretically, both age categories are at risk for the infection. The immune response of cats towards *A. abstrusus* infection is heterogeneous and unpredictable (Schnyder et al., 2014) and although experimental studies showed that the repeated administration of small numbers of L3s may prevent clinical signs and larval excretion (Hamilton, 1969), the paucity of data available on this topic, under natural conditions, does not fully clarify whether infected animals are protected against subsequent infections.

According to the results of the present survey, *T. brevior* is the second most frequently detected lungworm species of cats. Its presence has been confirmed in islands (i.e. Ibiza, Sicily, Sardinia and Crete) and continental areas (Italy, Greece, Bosnia and Herzegovina) of the Mediterranean basin (Traversa and Di Cesare, 2013; Brianti et al., 2014a; Alić et al., 2015; Diakou et al., 2015), and documented, for the first time, in domestic cats from the Balkans. Of note, the finding of this nematode species in Bulgaria supports previous data on the occurrence of this parasite in wild felids from the same geographical area (Jančev and Genov, 1978).

The occurrence of lungworm infections in wild felids provides interesting arguments for discussion of the alleged increases in prevalence of *T. brevior* across Europe, an event epidemiologically associated with a spill-over effect. This phenomenon occurs when a reservoir population, affected by high pathogen prevalence, interacts with a susceptible one (Power and Mitchell, 2004). In the case of *T. brevior*, this occurrence cannot be totally ruled out, considering wild and domestic cats may share habitats (Randi et al., 2001; Falsone et al., 2014). Notably, the diagnosis of *T. brevior* infection in most of the cats younger than 1 year of age further indicates that a direct transmission from the queen to pre-weaned kittens may occur (Brianti et al., 2013).

Eucoleus aerophilus, a respiratory nematode widespread across Europe, has been previously detected in cats from Belgium, Bulgaria, Greece, Italy, Portugal and Romania (see also, Mircean et al., 2010; Traversa et al., 2010; Capári et al., 2013; Knaus et al., 2014a; Di Cesare et al., 2015b). The simultaneous diagnosis of *A. abstrusus* in more than half of the cats positive for this capillarid species indicates that both pathogens may share the same transmission pathway, probably via paratenic hosts (i.e. birds, small rodents and insectivores) which previously fed on gastropods and earthworms (Woods et al., 2003). In addition, data demonstrated that cats are also infected by other capillarid nematodes, whose eggs should be morphologically and molecularly differentiated to achieve a correct diagnosis. Indeed, the differentiation between nematodes of the genera *Eucoleus* and *Trichuris* (e.g. *Trichuris felis*, *Trichuris campanula* and *Trichuris serrata*) should be considered when capillarid eggs are detected (Traversa et al., 2011; Ketzis et al., 2015a,b). However, the possibility that these eggs represented pseudoparasites in the cat faeces cannot be ruled out.

Oslerys rostratus has been diagnosed in cats from Italy, Spain, Hungary and France, besides its previous detection in Israel (Gerichter, 1949), Sri Lanka (Seneviratna, 1955), the United States (Ash, 1970), Spain (Juste et al., 1992; Millán and Casanova, 2009), and Italy (Brianti et al., 2014b; Varcasia et al., 2015). Scant data on the biology, ecology and clinical features of *O. rostratus* (Seneviratna, 1959) currently impair a thorough assessment of its distribution and the low prevalence of the feline oslerosis in Europe could also be associated with difficulties in diagnosis. Indeed, L1s are shed in the environment intermittently, and for a limited time period (Brianti et al., 2014b); in addition, when adult *O. rostratus* settle in the peri-bronchial tissues, encapsulated by a strong fibrous reaction (i.e. the so called “regressive stage” of the infection), the production of larvae may cease (Brianti et al., 2014b). It should be considered that, due to the scarce information available on the morphology of *O. rostratus* larvae (which are similar to *A. abstrusus* and *T. brevior* L1s), its correct identification is challenging.

Approximately half of metastrongyloid larvae analysed in this study were outside their reference length range (i.e. 360–390 µm, 300–310 µm, 300–320 µm, for *A. abstrusus*, *T. brevior* and *O. rostratus*, respectively) (Gerichter, 1949). This finding indicates that the differentiation of feline metastrongyloids cannot be exclusively based on the evaluation of their length, but requires an appreciation of the shape of anterior and posterior extremities (Gerichter, 1949; Brianti et al., 2014a; Giannelli et al., 2014b). The diagnosis of lungworm infection is, however, essential for planning appropriate therapeutic protocols and preventative measures (Gerardin et al., 2011; Elsheikha et al., 2016). Although most animals did not display clinical signs, some presented with recurrent but transitory signs, particularly cough, dyspnoea and nasal discharge. Remarkably, three out of 14 cats showing clinical signs most likely died as a consequence of high infection burdens of *A. abstrusus* (358,925 LPG) in combination with young age (7 months). This confirms that cats with high LPG have a higher probability of developing severe symptoms (Genchi et al., 2014). Although the

actual causes leading to the death of four animals were not assessed here, it is acknowledged that young, debilitated and immunosuppressed animals may succumb to feline troglodylosis (Brianti et al., 2014a; Giannelli et al., 2014a), or aelurostrongylosis (Elsheikha et al., 2016), especially when it evolves into a hyper-infection syndrome (Philbey et al., 2014), or to irreversible pulmonary hypertension (Crisi et al., 2015). For this reason, a correct diagnosis followed by an efficacious therapeutic protocol is pivotal in the management of feline lungworm infections. In this study, a single administration of the combination of fipronil, (S)-methoprene, eprinomectin and praziquantel (Broadline[®], Merial) proved to be effective for the reduction of lungworm burdens and resolution of clinical signs, as already reported under experimental conditions (Knaus et al., 2014b, 2015) and in cats naturally exposed to these parasites (Rehbein et al., 2014; Giannelli et al., 2015a). Indeed, the overall efficacy of 99% against *A. abstrusus* and 100% against *T. brevior*, *O. rostratus* and *E. aerophilus*, indicates that this treatment is effective for the management of these parasitic infections.

Although this study was designed to screen a large population of animals using standardized laboratory procedures, the collection of a single faecal sample from each animal might have led to an underestimation of the overall prevalence of infections, potentially surmountable by using a serological test (Briggs et al., 2013; Zottler et al., 2017). Therefore, additional studies are needed to investigate the occurrence of respiratory nematodes in other countries, to assess the overall prevalence of feline lungworms, and to better understand the epidemiological patterns of these parasites. Indeed, feline lungworms represent a topic of increasing interest in the field of veterinary sciences (Giannelli et al., 2016b), as they are widespread and sometimes life-threatening parasites of domestic and wild felids. This study contributes to a better understanding of their epidemiology. Further areas of investigations may include (i) the development of ecological and climatic models, which will allow evaluation of the impact of environmental/climatic factors on the distribution of these parasites; (ii) surveys to assess the occurrence of lungworms in their gastropod and paratenic hosts; (iii) the development of reliable morphological keys and serological diagnostic devices; (iv) the provision of information for veterinarians and owners alike on the importance of administering correct treatments and subjecting the animals to regular follow-ups.

Acknowledgements

The authors would like to thank Maria Luisa Vitale (University of Bari, Italy), Eva-Maria Zottler (University of Zurich, Switzerland) and André Pereira (Universidade Nova de Lisboa) for their support with the laboratory procedures. This work was funded by Merial SAS (Europe). FB LH and MK are currently employees at Merial. The funders had no role in data collection, data analysis, or in the preparation of the manuscript.

References

- Abu-Madi, M.A., Al-Ahbab, D.A., Al-Mashhadani, M.M., Al-Ibrahim, R., Pal, P., Lewis, J.W., 2007. Patterns of parasitic infections in faecal samples from stray cat populations in Qatar. *J. Helminthol.* 81, 281–286.
- Alasaad, S., Morondo, P., Dacal-Rivas, V., Soriguer, R.C., Granados, J.E., Serrano, E., Zhu, X.Q., Rossi, L., Pérez, J.M., 2009. Bronchopulmonary nematode infection of *Capra pyrenaica* in the Sierra Nevada massif. *Spain. Vet. Parasitol.* 164, 340–343.
- Alić, A., Traversa, D., Duscher, G.G., Kadrić, M., Di Cesare, A., Hodžić, A., 2015. *Troglodylosis brevior* in an Eurasian lynx (*Lynx lynx*) from Bosnia and Herzegovina. *Parasit. Vectors.* 8, 653.
- Anderson, R.C., 2000. The superfamily Metastrongyloidea. In: Anderson, R.C. (Ed.), *Nematode Parasites of Vertebrates. Their Development and Transmission*. CABI, Wallingford, UK, pp. 129–229.
- Annoscia, G., Latrofa, M.S., Campbell, B.E., Giannelli, A., Ramos, R.A., Dantas-Torres, F., Brianti, E., Otranto, D., 2014. Simultaneous detection of the feline lungworms

- Troglostrongylus brevior* and *Aelurostrongylus abstrusus* by a newly developed duplex-PCR. *Vet. Parasitol.* 199, 172–178.
- Ash, L.R., 1970. Diagnostic morphology of the third-stage larvae of *Angiostrongylus cantonensis*, *Angiostrongylus vasorum*, *Aelurostrongylus abstrusus*, and *Anafilaroides rostratus* (Nematoda: Metastrongyloidea). *J. Parasitol.* 56, 249–253.
- Barutzki, D., Schaper, R., 2011. Results of parasitological examinations of faecal samples from cats and dogs in Germany between 2003 and 2010. *Parasitol. Res.* 109, 545–60.
- Beugnet, F., Bourdeau, P., Chalvet-Monfray, K., Cozma, V., Farkas, R., Guillot, J., Halos, L., Joachim, A., Lossou, B., Miró, G., Otranto, D., Renaud, M., Rinaldi, L., 2014. Parasites of domestic owned cats in Europe: co-infestations and risk factors. *Parasit. Vectors* 7, 291.
- Brianti, E., Gaglio, G., Giannetto, S., Annoscia, G., Latrofa, M.S., Dantas-Torres, F., Traversa, D., Otranto, D., 2012. *Troglostrongylus brevior* and *Troglostrongylus subcrenatus* (Strongylida: Crenosomatidae) as agents of broncho-pulmonary infestation in domestic cats. *Parasit. Vectors* 5, 178.
- Brianti, E., Gaglio, G., Napoli, E., Falsone, L., Giannelli, A., Annoscia, G., Varcasia, A., Giannetto, S., Mazzullo, G., Otranto, D., 2014b. Feline lungworm *Oslerus rostratus* (Strongylida: Filaridae) in Italy: first case report and histopathological findings. *Parasitol. Res.* 113, 3853–3857.
- Brianti, E., Gaglio, G., Napoli, E., Falsone, L., Giannetto, S., Latrofa, M.S., Giannelli, A., Dantas-Torres, F., Otranto, D., 2013. Evidence for direct transmission of the cat lungworm *Troglostrongylus brevior* (Strongylida: Crenosomatidae). *Parasitology* 140, 821–824.
- Brianti, E., Giannetto, S., Dantas-Torres, F., Otranto, D., 2014a. Lungworms of the genus *Troglostrongylus* (Strongylida: Crenosomatidae): neglected parasites for domestic cats. *Vet. Parasitol.* 202, 104–112.
- Briggs, K.R., Yaros, J.P., Liotta, J.L., Lucio-Forster, A., Lee, A.C., Bowman, D.D., 2013. Detecting *Aelurostrongylus abstrusus*-specific IgG antibody using an immunofluorescence assay. *J. Feline Med. Surg.* 15, 1114–1118.
- Capári, B., Hamel, D., Visser, M., Winter, R., Pfister, K., Rehbein, S., 2013. Parasitic infections of domestic cats, *Felis catus*, in western Hungary. *Vet. Parasitol.* 192, 33–42.
- Colella, V., Giannelli, A., Brianti, E., Ramos, R.A., Cantacessi, C., Dantas-Torres, F., Otranto, D., 2015. Feline lungworms unlock a novel mode of parasite transmission. *Sci. Rep.* 5, 13105.
- Colella, V., Mutafchiev, Y., Cavallera, M.A., Giannelli, A., Lia, R.P., Dantas-Torres, F., Otranto, D., 2016. Development of *Crenosoma vulpis* in the common garden snail *Cornu aspersum*: implications for epidemiological studies. *Parasit. Vectors* 9, 208.
- Crisi, P.E., Traversa, D., Di Cesare, A., Luciani, A., Civitella, C., Santori, D., Boari, A., 2015. Irreversible pulmonary hypertension associated with *Troglostrongylus brevior* infection in a kitten. *Res. Vet. Sci.* 102, 223–227.
- Deplazes, P., Eckert, J., Mathis, A., von Samson-Himmelstjerna, G., Zahner, H., 2016. *Parasitology in Veterinary Medicine*. Wageningen Academic Publishers, Wageningen.
- Di Cesare, A., Crisi, P.E., Di Giulio, E., Veronesi, F., Frangipane di Regalbano, A., Talone, T., Traversa, D., 2013. Larval development of the feline lungworm *Aelurostrongylus abstrusus* in *Helix aspersa*. *Parasitol. Res.* 112, 3101–3108.
- Di Cesare, A., Di Francesco, G., Frangipane di Regalbano, A., Eleni, C., De Liberato, C., Marruchella, G., Iorio, R., Malatesta, D., Romanucci, M.R., Bongiovanni, L., Cassini, R., Traversa, D., 2015. Retrospective study on the occurrence of the feline lungworms *Aelurostrongylus abstrusus* and *Troglostrongylus* spp. in endemic areas of Italy. *Vet. J.* 203, 233–238.
- Di Cesare, A., Laiaccona, F., Iorio, R., Marangi, M., Menegotto, A., 2016. *Aelurostrongylus abstrusus* in wild felids of South Africa. *Parasitol. Res.* 115, 3731–3735.
- Di Cesare, A., Veronesi, F., Traversa, D., 2015. Felid Lungworms and Heartworms in Italy: More Questions than Answers? *Trends Parasitol.* 31, 665–675.
- Diakou, A., Di Cesare, A., Barros, L.A., Morelli, S., Halos, L., Beugnet, F., Traversa, D., 2015. Occurrence of *Aelurostrongylus abstrusus* and *Troglostrongylus brevior* in domestic cats in Greece. *Parasit. Vectors* 8, 590.
- Elsheikha, H.M., Schnyder, M., Traversa, D., Di Cesare, A., Wright, I., Lacher, D.W., 2016. Updates on feline aelurostrongylosis and research priorities for the next decade. *Parasit. Vectors* 9, 389.
- Euzéby, J., 1981. Diagnostic experimental des helminthoses animals. In: Euzéby, J. (Ed.), *Livre 1: Diagnostic Ante Mortem. Informations techniques des services vétérinaires*. Ministère de l'Agriculture, Paris, France, pp. 303–307.
- Falsone, L., Brianti, E., Gaglio, G., Napoli, E., Anile, S., Mallia, E., Giannelli, A., Poglayen, G., Giannetto, S., Otranto, D., 2014. The European wildcats (*Felis silvestris silvestris*) as reservoir hosts of *Troglostrongylus brevior* (Strongylida: Crenosomatidae) lungworms. *Vet. Parasitol.* 205, 193–198.
- Fiorello, C.V., Robbins, R.G., Maffei, L., Wade, S.E., 2006. Parasites of free-ranging small canids and felids in the Bolivian Chaco. *J. Zool. Wildl. Med.* 37, 130–134.
- Foster, S.F., Martin, P., Braddock, J.A., Malik, R., 2004. A retrospective analysis of feline bronchoalveolar lavage cytology and microbiology (1995–2000). *J. Feline Med. Surg.* 6, 189–198.
- Genchi, M., Ferrari, N., Fonti, P., De Francesco, I., Piazza, C., Viglietti, A., 2014. Relation between *Aelurostrongylus abstrusus* larvae excretion, respiratory and radiographic signs in naturally infected cats. *Vet. Parasitol.* 206, 182–187.
- Gerdin, J.A., Slater, M.R., Makolinski, K.V., Looney, A.L., Appel, L.D., Martin, N.M., McDonough, S.P., 2011. Post-mortem findings in 54 cases of anesthetic associated death in cats from two spay-neuter programs in New York State. *J. Feline Med. Surg.* 13, 959–966.
- Gerichter, C.B., 1949. Studies on the nematodes parasitic in the lungs of Felidae in Palestine. *Parasitology* 39, 251–262.
- Giannelli, A., Brianti, E., Varcasia, A., Colella, V., Tamponi, C., Di Paola, G., Knaus, M., Halos, L., Beugnet, F., Otranto, D., 2015a. Efficacy of Broadline® spot-on against *Aelurostrongylus abstrusus* and *Troglostrongylus brevior* lungworms in naturally infected cats from Italy. *Vet. Parasitol.* 209, 273–277.
- Giannelli, A., Cantacessi, C., Colella, V., Dantas-Torres, F., Otranto, D., 2016b. Gastropod-borne helminths: A look at the snail-parasite interplay. *Trends Parasitol.* 32, 255–264.
- Giannelli, A., Colella, V., Abramo, F., do Nascimento Ramos, R.A., Falsone, L., Brianti, E., Varcasia, A., Dantas-Torres, F., Knaus, M., Fox, M.T., Otranto, D., 2015b. Release of lungworm larvae from snails in the environment: potential for alternative transmission pathways. *PLoS Negl. Trop. Dis.* 9, e0003722.
- Giannelli, A., Kirkova, Z., Abramo, F., Latrofa, M.S., Campbell, B., Zizzo, N., Cantacessi, C., Dantas-Torres, F., Otranto, D., 2016a. *Angiostrongylus chabaudi* in felids: New findings and a review of the literature. *Vet. Parasitol.* 228, 188–192.
- Giannelli, A., Passantino, G., Ramos, R.A., Lo Presti, G., Lia, R.P., Brianti, E., Dantas-Torres, F., Papadopoulos, E., Otranto, D., 2014a. Pathological and histological findings associated with the feline lungworm *Troglostrongylus brevior*. *Vet. Parasitol.* 204, 416–419.
- Giannelli, A., Ramos, R.A., Annoscia, G., Di Cesare, A., Colella, V., Brianti, E., Dantas-Torres, F., Mutafchiev, Y., Otranto, D., 2014b. Development of the feline lungworms *Aelurostrongylus abstrusus* and *Troglostrongylus brevior* in *Helix aspersa* snails. *Parasitology* 141, 563–569.
- González, P., Carbonell, E., Urios, V., Rozhnov, V.V., 2007. Coprology of *Panthera tigris altaica* and *Felis bengalensis euptilurus* from the Russian Far East. *J. Parasitol.* 93, 948–950.
- Hamilton, J.M., 1969. Production of immunity in the cat against lungworm disease by administration of third-stage larvae. *J. Comp. Pathol.* 79, 161–165.
- Hobmaier, M., Hobmaier, A., 1935. Intermediate hosts of *Aelurostrongylus abstrusus* of the cat. *Proc. Soc. Exp. Biol. Med.* 32, 1641–1647.
- Hodžić, A., Bruckschwaiger, P., Duscher, G.G., Glawitschnig, W., Fuehrer, H.P., 2016. High prevalence of *Eucoleus boehmi* (syn. *Capillaria boehmi*) in foxes from western Austria. *Parasitol. Res.* 115, 3275–3278.
- Jančev, J., Genov, T., 1978. Helminthofauna of the wild cat (*Felis silvestris* Schreb.) in Bulgaria. *Helminthologia* 6, 81–101.
- Jefferies, R., Vrhovec, M.G., Wallner, N., Catalan, D.R., 2010. *Aelurostrongylus abstrusus* and *Troglostrongylus* sp. (Nematoda: Metastrongyloidea) infections in cats inhabiting Ibiza, Spain. *Vet. Parasitol.* 173, 344–348.
- Jeżewski, W., Buńkowska-Gawlik, K., Hildebrand, J., Perec-Matysiak, A., Laskowski, Z., 2013. Intermediate and paratenic hosts in the life cycle of *Aelurostrongylus abstrusus* in natural environment. *Vet. Parasitol.* 198, 401–405.
- Juste, R.A., Garcia, A.L., Mencía, L., 1992. Mixed infestation of a domestic cat by *Aelurostrongylus abstrusus* and *Oslerus rostratus*. *Angew. Parasitol.* 33, 56–60.
- Ketzis, J.K., Shell, L., Chinault, S., Pemberton, C., Pereira, M.M., 2015. The prevalence of *Trichuris* spp. infection in indoor and outdoor cats on St. Kitts. *J. Infect. Dev. Ctries.* 9, 111–113.
- Ketzis, J.K., Verma, A., Burgess, G., 2015. Molecular characterization of *Trichuris serrata*. *Parasitol. Res.* 114, 1993–1995.
- Knaus, M., Chester, S.T., Rosentel, J., Kühnert, A., Rehbein, S., 2014b. Efficacy of a novel topical combination of fipronil, (S)-methoprene, eprinomectin and praziquantel against larval and adult stages of the cat lungworm, *Aelurostrongylus abstrusus*. *Vet. Parasitol.* 202, 64–68.
- Knaus, M., Kusi, I., Rapti, D., Xhaxhiu, D., Winter, R., Visser, M., Rehbein, S., 2011. Endoparasites of cats from the Tirana area and the first report on *Aelurostrongylus abstrusus* (Railliet, 1898) in Albania. *Wien Klin Wochenschr.* 123, S:31–35.
- Knaus, M., Rapti, D., Shukullari, E., Kusi, I., Postoli, R., Xhaxhiu, D., Silaghi, C., Hamel, D., Visser, M., Winter, R., Rehbein, S., 2014a. Characterisation of ecto- and endoparasites in domestic cats from Tirana, Albania. *Parasitol. Res.* 113, 3361–3371.
- Knaus, M., Shukullari, E., Rapti, D., Rehbein, S., 2015. Efficacy of Broadline against *Capillaria aerophila* lungworm infection in cats. *Parasitol. Res.* 114, 1971–1975.
- Latrofa, M.S., Lia, R.P., Giannelli, A., Colella, V., Santoro, M., D'Alessio, N., Campbell, B. E., Parisi, A., Dantas-Torres, F., Mutafchiev, Y., Veneziano, V., Otranto, D., 2015. *Crenosoma vulpis* in wild and domestic carnivores from Italy: a morphological and molecular study. *Parasitol. Res.* 114, 3611–3617.
- López, C., Panadero, R., Paz, A., Sánchez-Andrade, R., Díaz, P., Díez-Baños, P., Morondo, P., 2005. Larval development of *Aelurostrongylus abstrusus* (Nematoda, Angiostrongylidae) in experimentally infected *Cerutuella (Cernuella) virgata* (Mollusca, Helicidae). *Parasitol. Res.* 95, 13–16.
- Matos, M., Alho, A.M., Owen, S.P., Nunes, T., Madeira De Carvalho, L., 2015. Parasite control practices and public perception of parasitic diseases: A survey of dog and cat owners. *Prev. Vet. Med.* 122, 174–180.
- McGarry, J.W., Morgan, E.R., 2009. Identification of first-stage larvae of metastrongyles from dogs. *Vet. Rec.* 165, 258–261.
- Millán, J., Casanova, J.C., 2009. High prevalence of helminth parasites in feral cats in Majorca Island (Spain). *Parasitol. Res.* 106, 183–188.
- Mircean, V., Titilincu, A., Vasile, C., 2010. Prevalence of endoparasites in household cat (*Felis catus*) populations from Transylvania (Romania) and association with risk factors. *Vet. Parasitol.* 171, 163–166.
- Miró, G., Montoya, A., Jiménez, S., Frisuelos, C., Mateo, M., Fuentes, I., 2004. Prevalence of antibodies to *Toxoplasma gondii* and intestinal parasites in stray, farm and household cats in Spain. *Vet. Parasitol.* 126, 249–255.
- Morgan, E.R., Jefferies, R., Krajewski, M., Ward, P., Shaw, S.E., 2009. Canine pulmonary angiostrongylosis: the influence of climate on parasite distribution. *Parasitol. Int.* 58, 406–410.

- Morgan, E.R., Jefferies, R., van Otterdijk, L., McEniry, R.B., Allen, F., Bakewell, M., Shaw, S.E., 2010. *Angiostrongylus vasorum* infection in dogs: Presentation and risk factors. *Vet. Parasitol.* 173, 255–261.
- Nabais, J., Alho, A.M., Gomes, L., Ferreira da Silva, J., Nunes, T., Vicente, G., Madeira de Carvalho, L., 2014. *Aelurostrongylus abstrusus* in cats and *Angiostrongylus vasorum* in dogs from Lisbon, Portugal. *Acta Parasitol. Port.* 20, 35–40.
- Otranto, D., Brianti, E., Dantas-Torres, F., 2013. *Troglostrongylus brevior* and a nonexistent 'dilemma'. *Trends Parasitol.* 29, 517–518.
- Otranto, D., 2015. Diagnostic challenges and the unwritten stories of dog and cat parasites. *Vet. Parasitol.* 212, 54–61.
- Owen, I.L., 2005. Parasitic zoonoses in Papua New Guinea. *J. Helminthol.* 79, 1–14.
- Patterson-Kane, J.C., Gibbons, L.M., Jefferies, R., Morgan, E.R., Wenzlow, N., Redrobe, S.P., 2009. Pneumonia from *Angiostrongylus vasorum* infection in a red panda (*Ailurus fulgens fulgens*). *J. Vet. Diagn. Invest.* 21, 270–273.
- Payo-Puente, P., Botelho-Dinis, M., Carvaja Uruña, A.M., Payo-Puente, M., Gonzalo-Orden, J.M., Rojo-Vazquez, F.A., 2008. Prevalence study of the lungworm *Aelurostrongylus abstrusus* in stray cats of Portugal. *J. Feline Med. Surg.* 10, 242–246.
- Philbey, A.W., Krause, S., Jefferies, R., 2014. Verminous pneumonia and enteritis due to hyperinfection with *Aelurostrongylus abstrusus* in a kitten. *J. Comp. Pathol.* 150, 357–360.
- Power, A.G., Mitchell, C.E., 2004. Pathogen spillover in disease epidemics. *Am. Nat.* 164, S79–89.
- Randi, E., Pierpaoli, M., Beaumont, M., Ragni, B., Sforzi, A., 2001. Genetic identification of wild and domestic cats (*Felis silvestris*) and their hybrids using Bayesian clustering methods. *Mol. Biol. Evol.* 18, 1679–1693.
- Rehbein, S., Capári, B., Duscher, G., Keidane, D., Kirkova, Z., Petkevičius, S., Rapti, D., Wagner, A., Wagner, T., Chester, S.T., Rosentel, J., Tielemans, E., Visser, M., Winter, R., Kley, K., Knaus, M., 2014. Efficacy against nematode and cestode infections and safety of a novel topical fipronil, (S)-methoprene, eprinomectin and praziquantel combination product in domestic cats under field conditions in Europe. *Vet. Parasitol.* 202, 10–17.
- Reperant, L.A., Hegglin, D., Tanner, I., Fischer, C., Deplazes, P., 2009. Rodents as shared indicators for zoonotic parasites of carnivores in urban environments. *Parasitology* 136, 329–337.
- Schnyder, M., Di Cesare, A., Basso, W., Guscetti, F., Riond, B., Glaus, T., Crisi, P., Deplazes, P., 2014. Clinical, laboratory and pathological findings in cats experimentally infected with *Aelurostrongylus abstrusus*. *Parasitol. Res.* 113, 1425–1433.
- Schuster, R.K., Mustafa, M.B., Baskar, J.V., Rosentel, J., Chester, S.T., Knaus, M., 2016. Efficacy of a topical combination of fipronil, (S)-methoprene, eprinomectin and praziquantel (Broadline[®]) against naturally acquired infections with cestodes of the genus *Joyeuxiella* in cats. *Parasitol. Res.* 115, 2679–2684.
- Seneviratna, P., 1955. Observation on helminth infection in cats in Kandy district, Ceylon. *Ceylon Vet. J.* 3, 54–58.
- Seneviratna, P., 1959. Studies on *Anafilaroides rostratus* Gerichter, 1949 in cats. II. The life cycle. *J. Helminthol.* 33, 109–122.
- Soulsby, E.J.L., 1965. *Textbook of Veterinary Clinical Parasitology*. Blackwell, Oxford.
- Takeuchi-Storm, N., Mejer, H., Al-Sabi, M.N., Olsen, C.S., Thamsborg, S.M., Enemark, H.L., 2015. Gastrointestinal parasites of cats in Denmark assessed by necropsy and concentration McMaster technique. *Vet. Parasitol.* 214, 327–332.
- Tamponi, C., Varcasia, A., Brianti, E., Pipia, A.P., Frau, V., Pinna Parpaglia, M.L., Sanna, G., Garippa, G., Otranto, D., Scala, A., 2014. New insights on metastrongyloid lungworms infecting cats of Sardinia, Italy. *Vet. Parasitol.* 203, 222–226.
- Taubert, A., Pantchev, N., Vrhovec, M.G., Bauer, C., Hermosilla, C., 2009. Lungworm infections (*Angiostrongylus vasorum*, *Crenosoma vulpis*, *Aelurostrongylus abstrusus*) in dogs and cats in Germany and Denmark in 2003–2007. *Vet. Parasitol.* 159, 175–180.
- Taylor, M.A., Coop, R.L., Wall, R.L., 2016. *Veterinary Parasitology*. Wiley Blackwell, Oxford.
- Tolnai, Z., Széll, Z., Sréter, T., 2015. Environmental determinants of the spatial distribution of *Angiostrongylus vasorum*, *Crenosoma vulpis* and *Eucoleus aerophilus* in Hungary. *Vet. Parasitol.* 207, 355–358.
- Traversa, D., Di Cesare, A., Conboy, G., 2010. Canine and feline cardiopulmonary parasitic nematodes in Europe: emerging and underestimated. *Parasit. Vectors* 3, 62.
- Traversa, D., Di Cesare, A., Lia, R.P., Castagna, G., Meloni, S., Heine, J., Strube, K., Milillo, P., Otranto, D., Meckes, O., Schaper, R., 2011. New insights into morphological and biological features of *Capillaria aerophila* (Trichocephalida, Trichuridae). *Parasitol. Res.* 109, S97–104.
- Traversa, D., Di Cesare, A., 2013. Feline lungworms: what a dilemma. *Trends Parasitol.* 29, 423–430.
- Traversa, D., Lia, R.P., Iorio, R., Boari, A., Paradies, P., Capelli, G., Avorio, S., Otranto, D., 2008. Diagnosis and risk factors of *Aelurostrongylus abstrusus* (Nematoda, Strongylida) infection in cats from Italy. *Vet. Parasitol.* 153, 182–186.
- Varcasia, A., Brianti, E., Tamponi, C., Pipia, A.P., Cabras, P.A., Mereu, M., Dantas-Torres, F., Scala, A., Otranto, D., 2015. Simultaneous infection by four feline lungworm species and implications for the diagnosis. *Parasitol. Res.* 114, 317–321.
- Varcasia, A., Tamponi, C., Brianti, E., Cabras, P.A., Boi, R., Pipia, A.P., Giannelli, A., Otranto, D., Scala, A., 2014. *Angiostrongylus chabaudi* Biocca, 1957: a new parasite for domestic cats? *Parasit. Vectors* 7, 588.
- Waap, H., Gomes, J., Nunes, T., 2014. Parasite communities in stray cat populations from Lisbon, Portugal. *J. Helminthol.* 88, 389–395.
- Woods, M., McDonald, R.A., Harris, S., 2003. Predation of wildlife by domestic cats *Felis catus* in Great Britain. *Mamm. Rev.* 33, 174–188.
- Yang, Y., Liang, H., 2015. Prevalence and risk factors of intestinal parasites in cats from China. *Biomed. Res. Int.* 2015, 967238.
- Zajac, A.M., 1994. Fecal examination in the diagnosis of parasitism. In: Sloss, M.W., Kemp, R.L., Zajac, A.M. (Eds.), *Veterinary Clinical Parasitology*. Iowa State University Press, Ames, IA, pp. 3–88.
- Zottler, E.M., Strube, C., Schnyder, M., 2017. Detection of specific antibodies in cats infected with the lung nematode *Aelurostrongylus abstrusus*. *Vet. Parasitol.* 235, 75–82.